ANDROLOGY AND STIS REVISION

Mohamed saeed MD



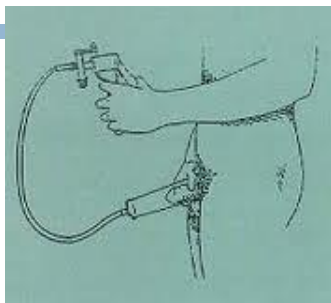

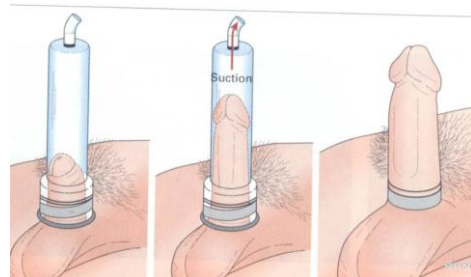

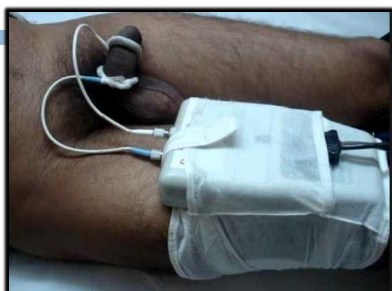

Dr. mohamed saeed MD 12/11/2017



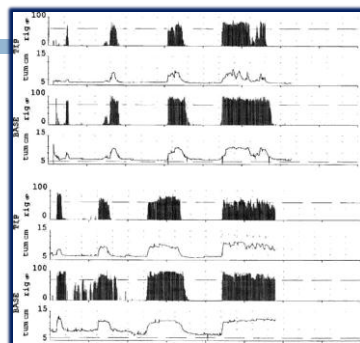

Dr. mohamed saeed MD 12/11/2017



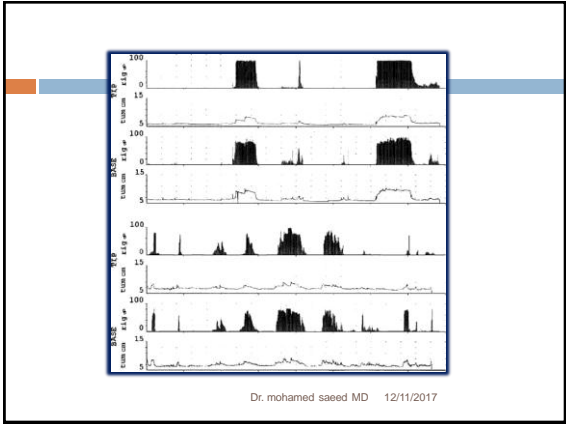

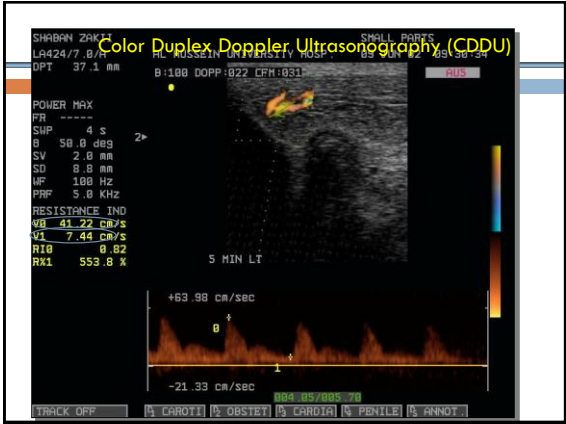

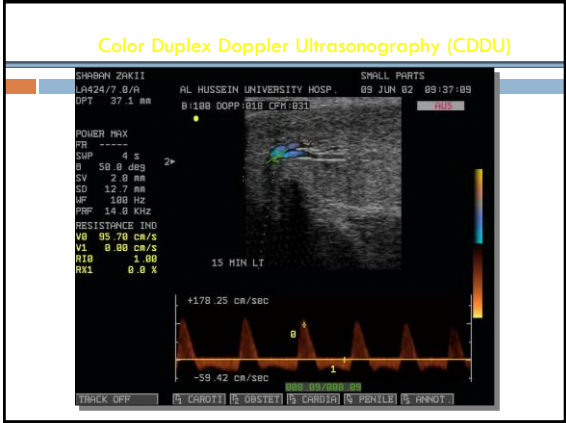

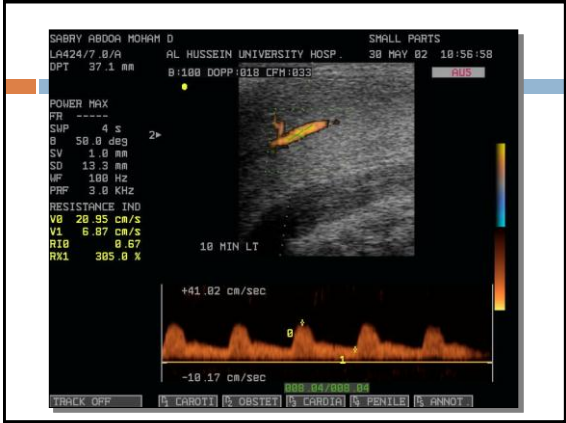

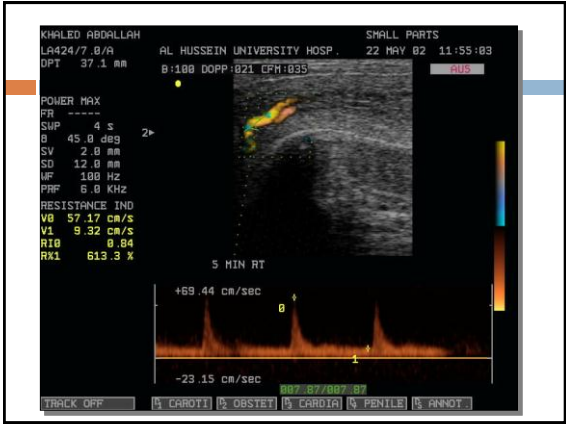

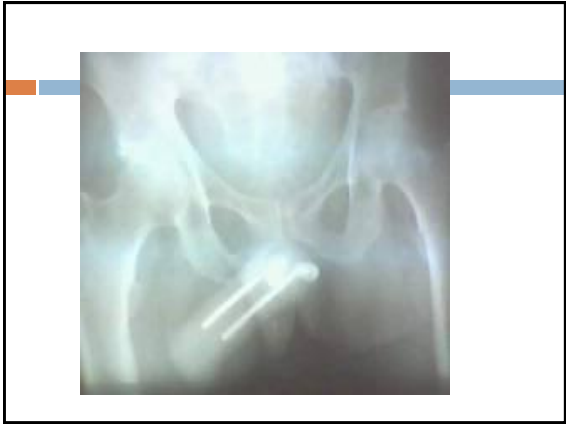

Inflatable



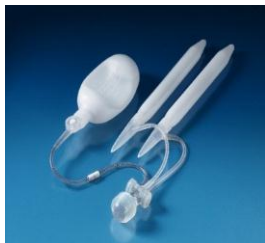

Malleable



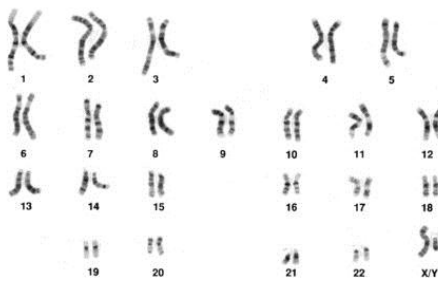

Normal Karyotype

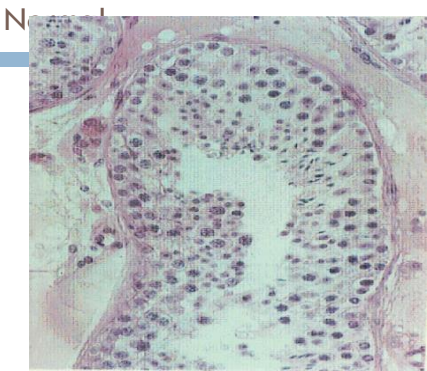

hypo



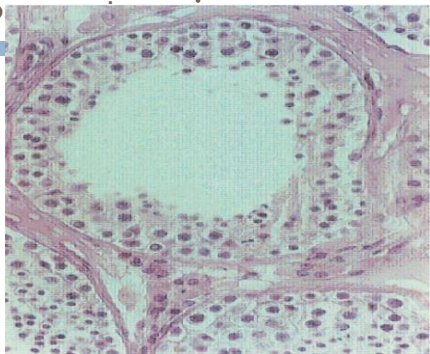

Sertoli

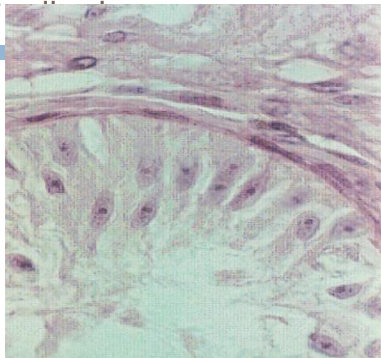

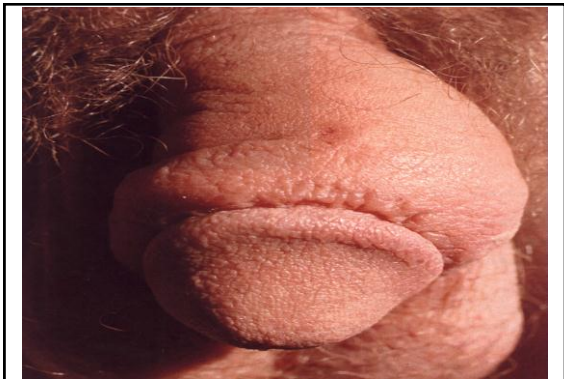

Penile venereal edema in NGU



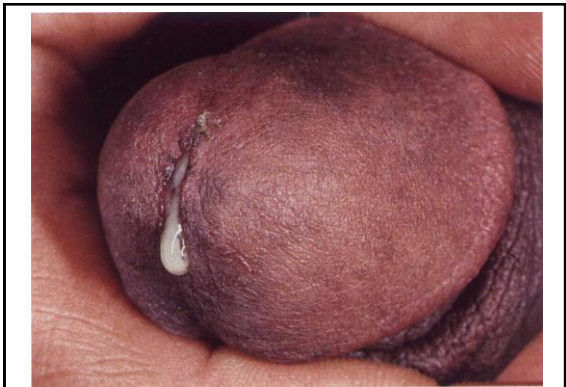

Gonococcal urethritis



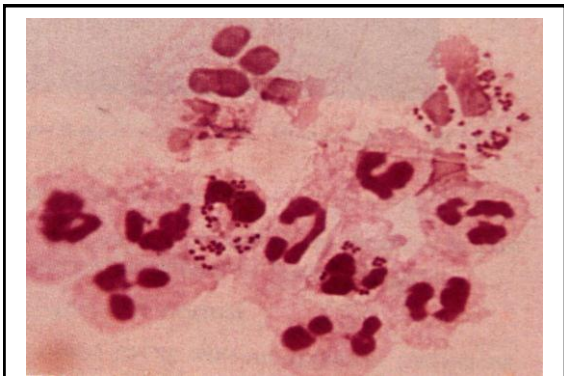

Gonococcal urethritis : Gram stained smear



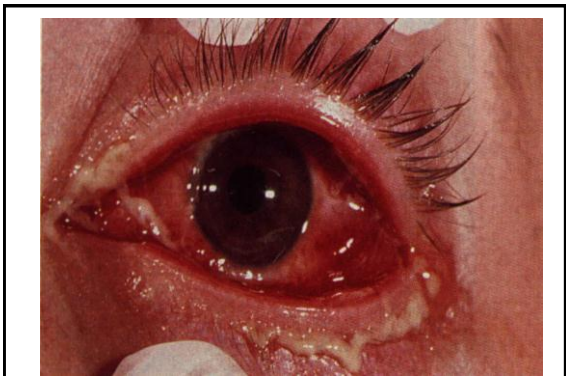

Gonococcal conjunctivitis



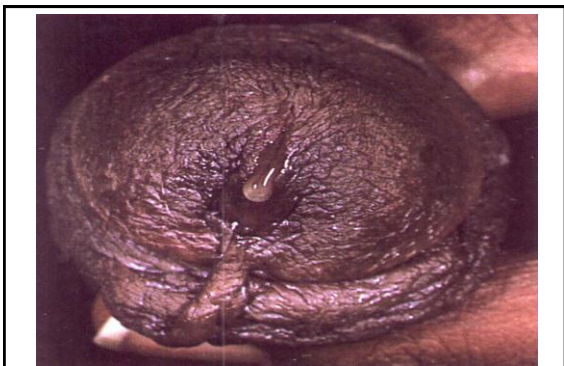

Nongonococcal urethritis



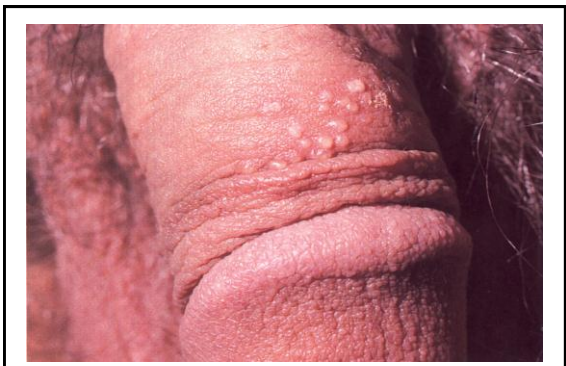

genital herpes



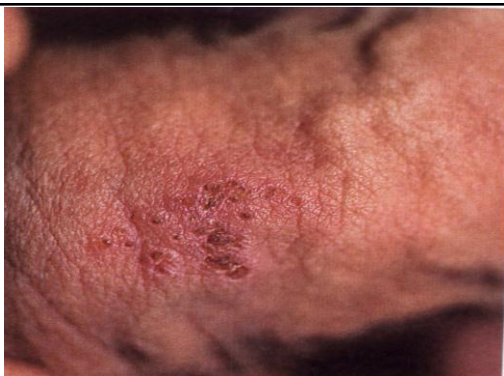

genital herpes



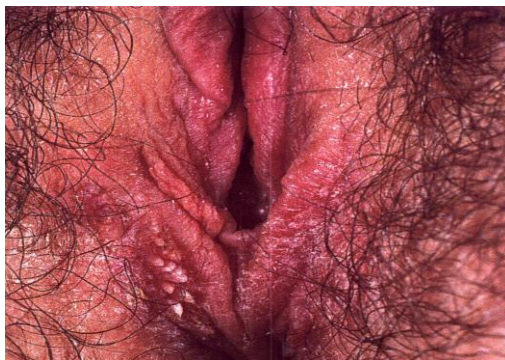

genital herpes



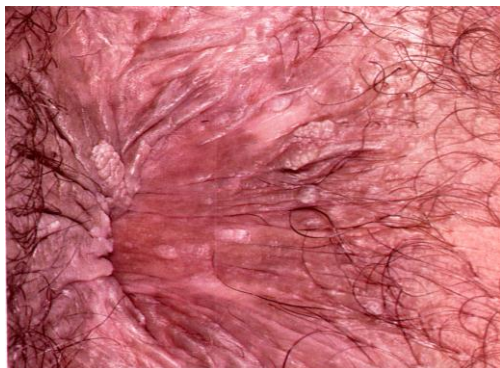

Perianal condyloma accuminata



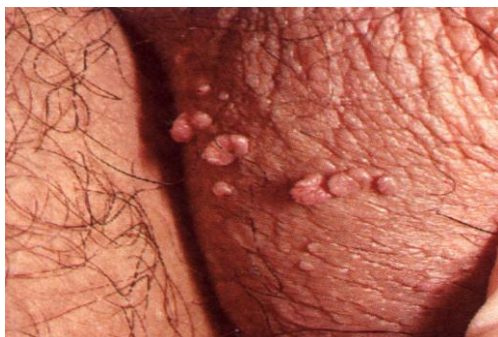

Genital warts of scrotum



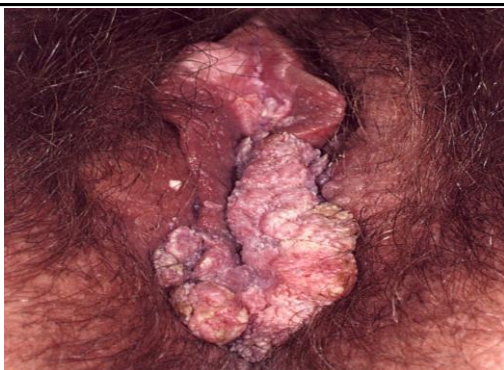

Giant condyloma of vulva



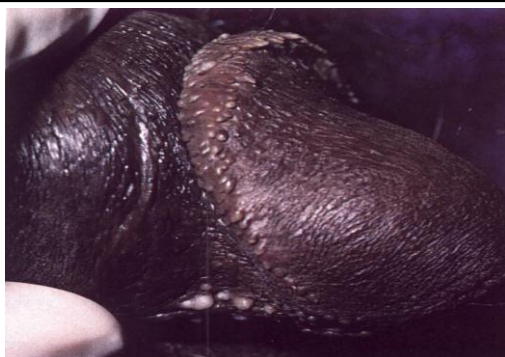

Pearly penile papules



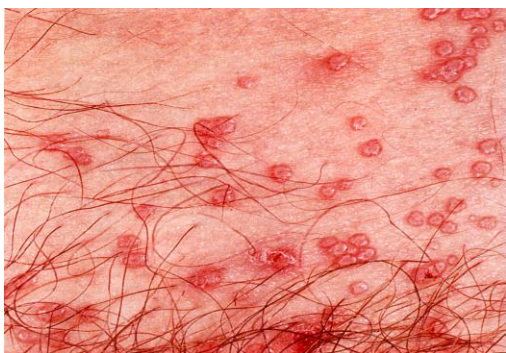

Molluscum contagiosum



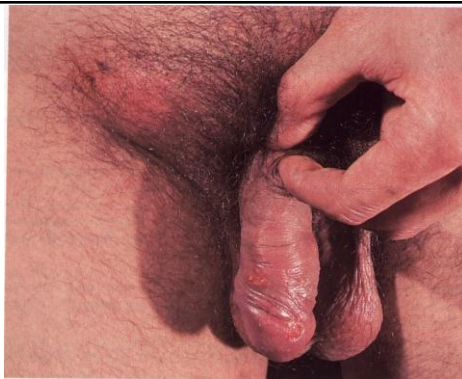

Chancroid



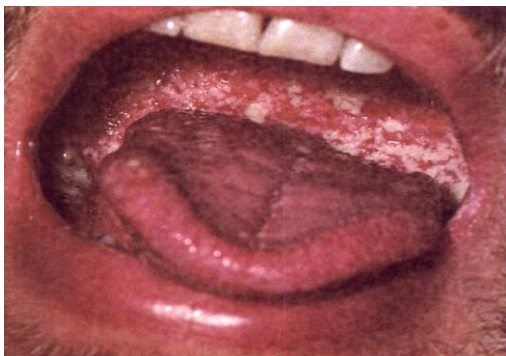

Oral Candidiasis in HIV patient



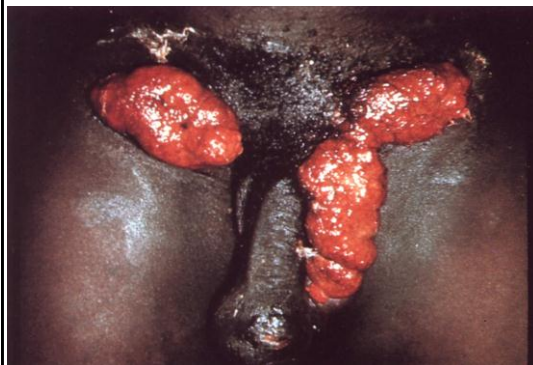

Donovanosis



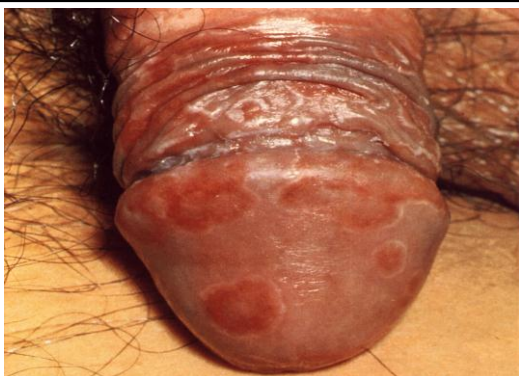

Reiter's syndrome



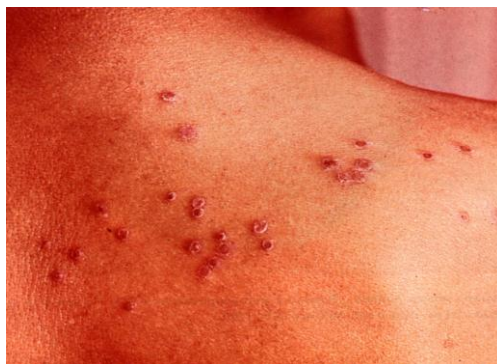

Reiter's syndrome :Keratoderma blenorrhagica



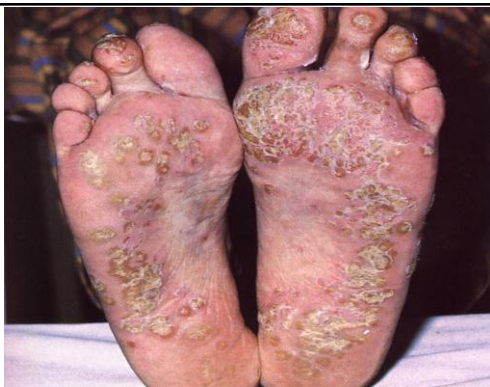

Severe Keratoderma blenorrhagica



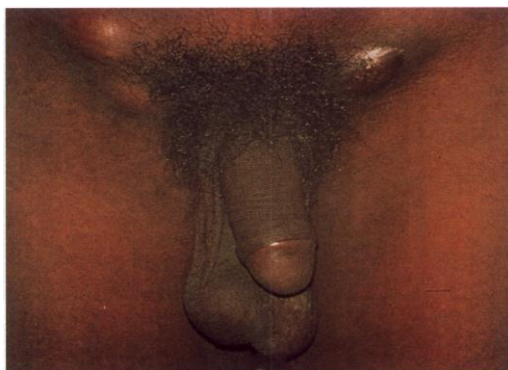

Lymphogranuloma venereum



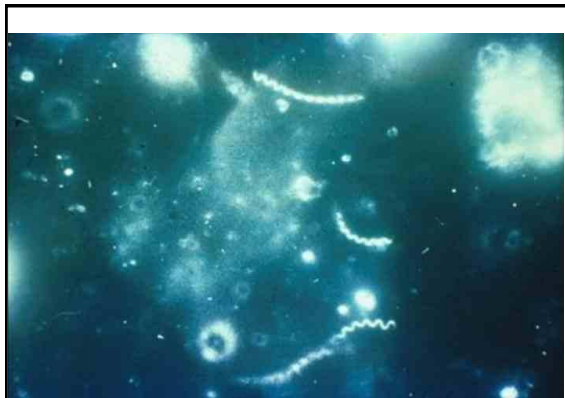

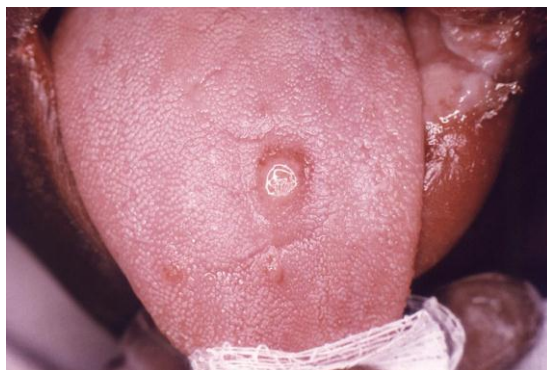

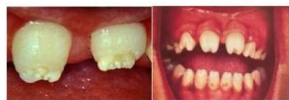

Hutchinson's teeth:
widely spaced, pegged teeth



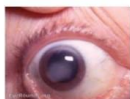

Keratitis



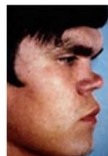

Frontal bossing
Saddle nose



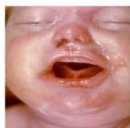

Snuffles